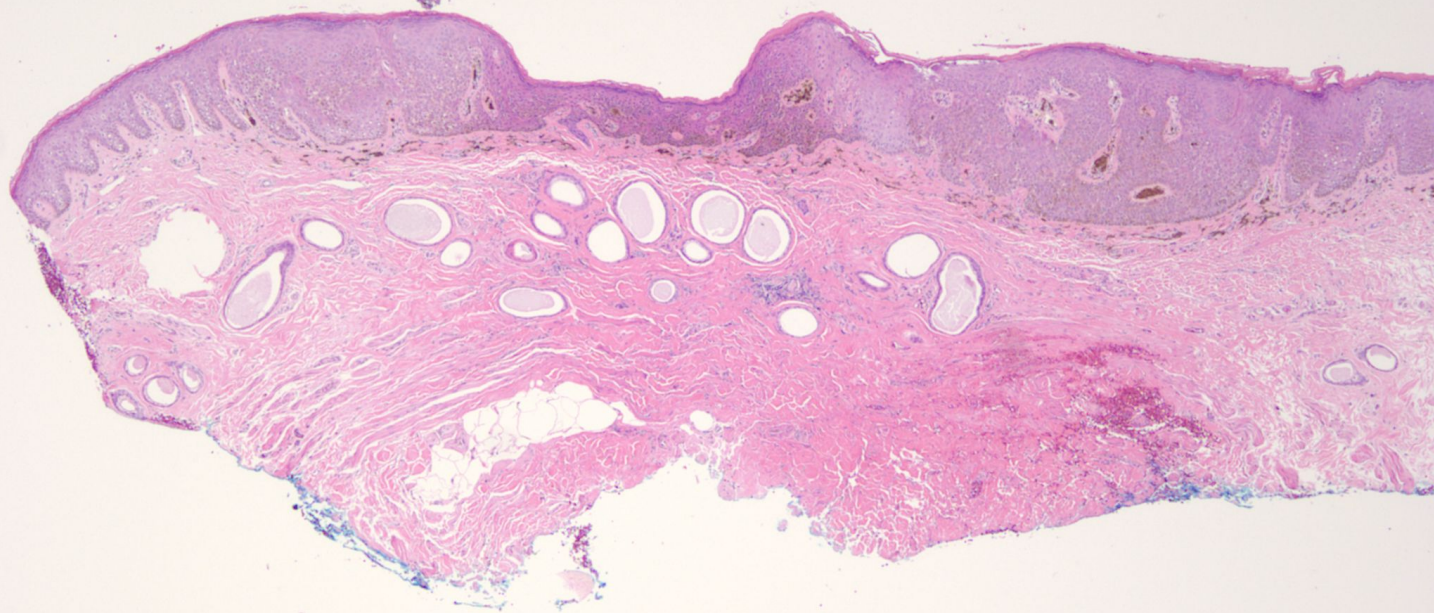
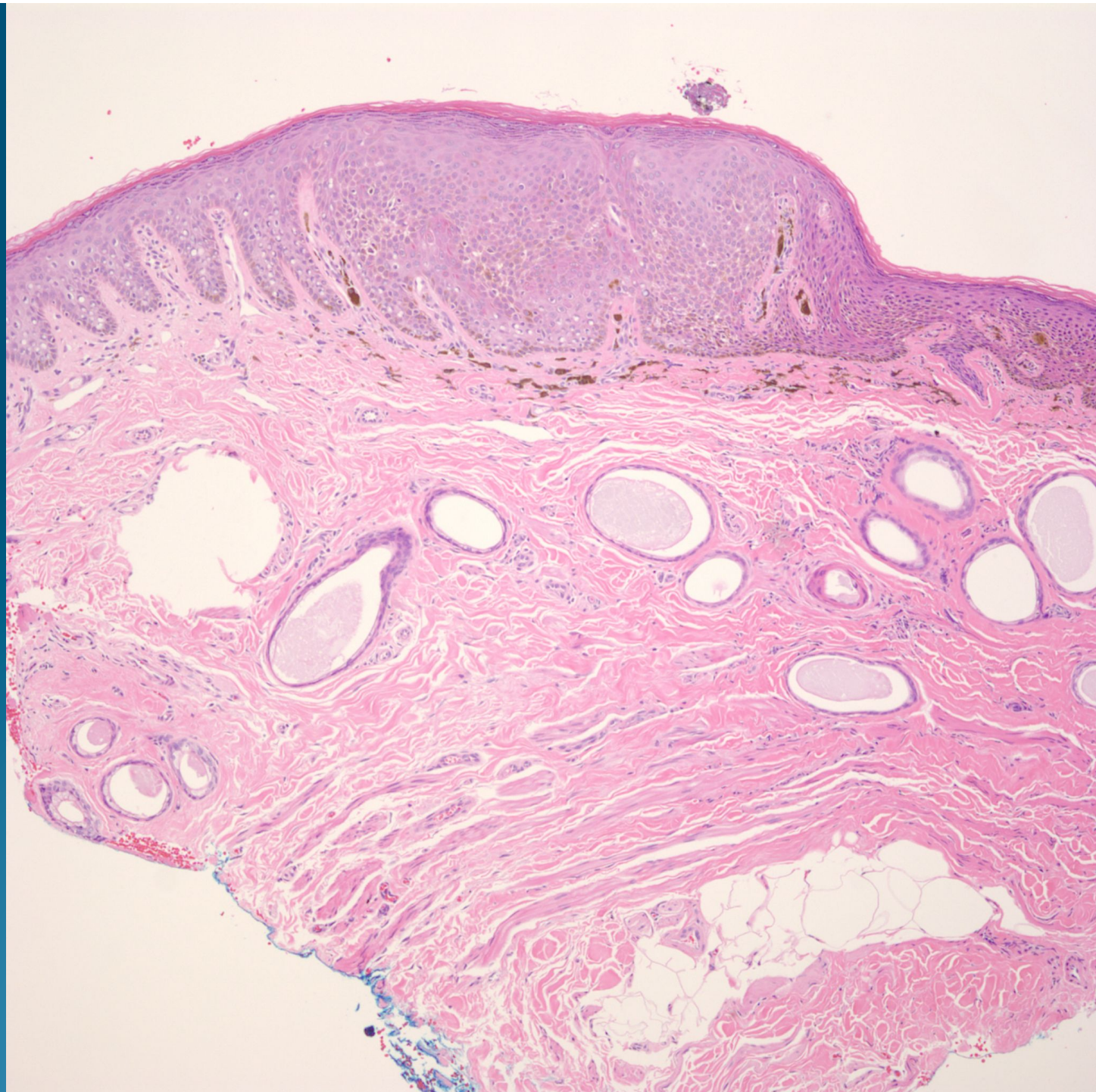
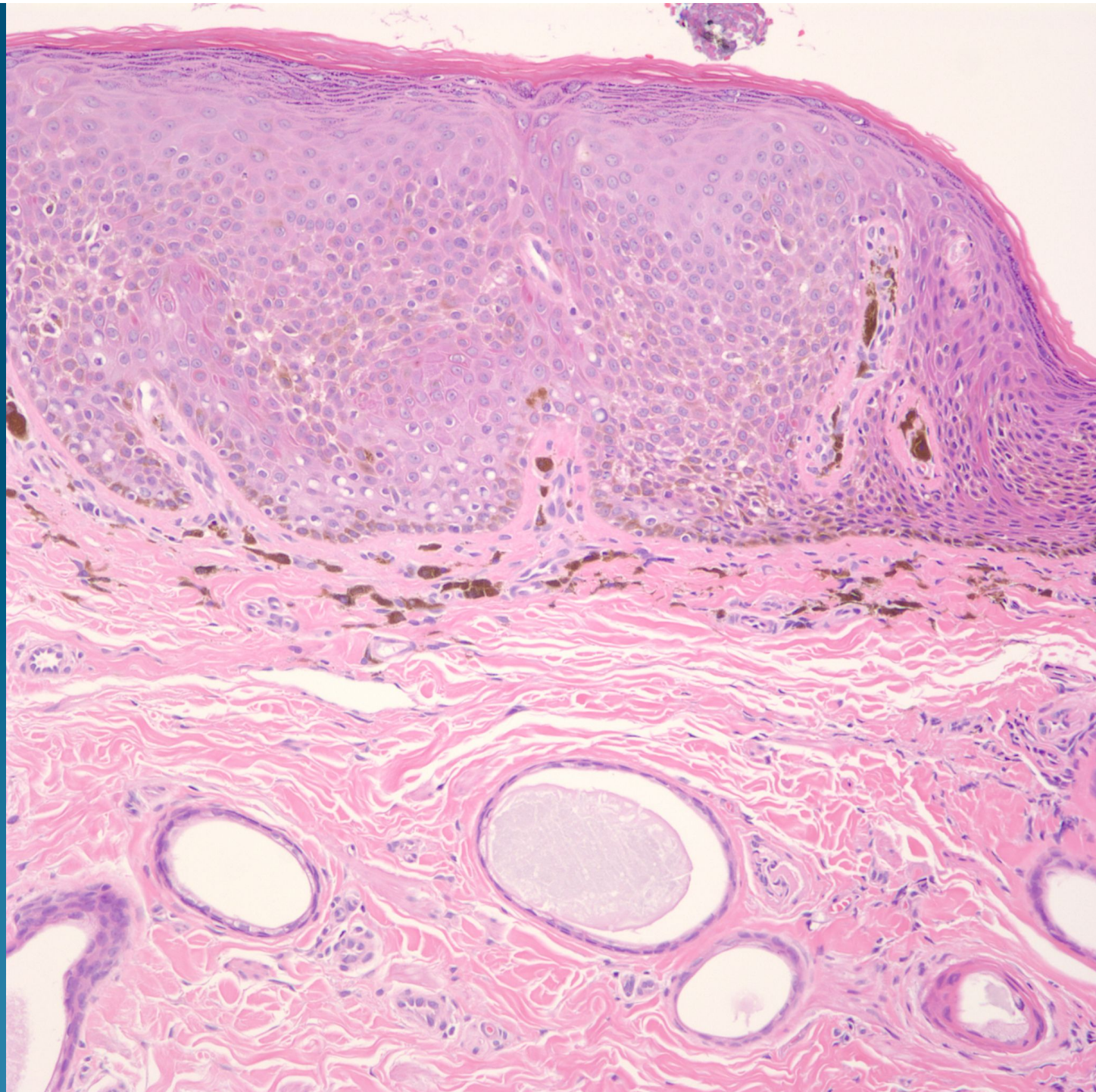
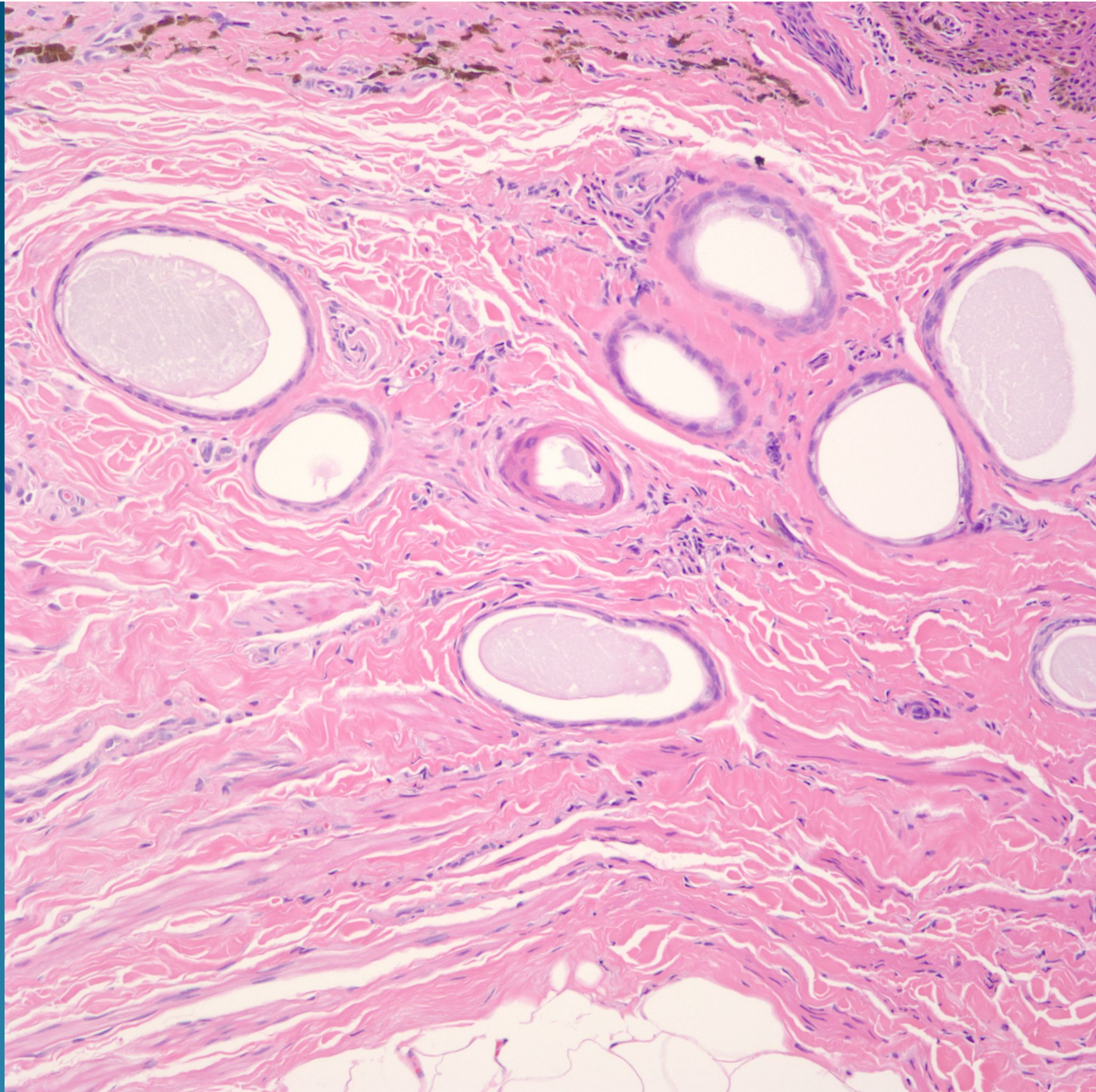
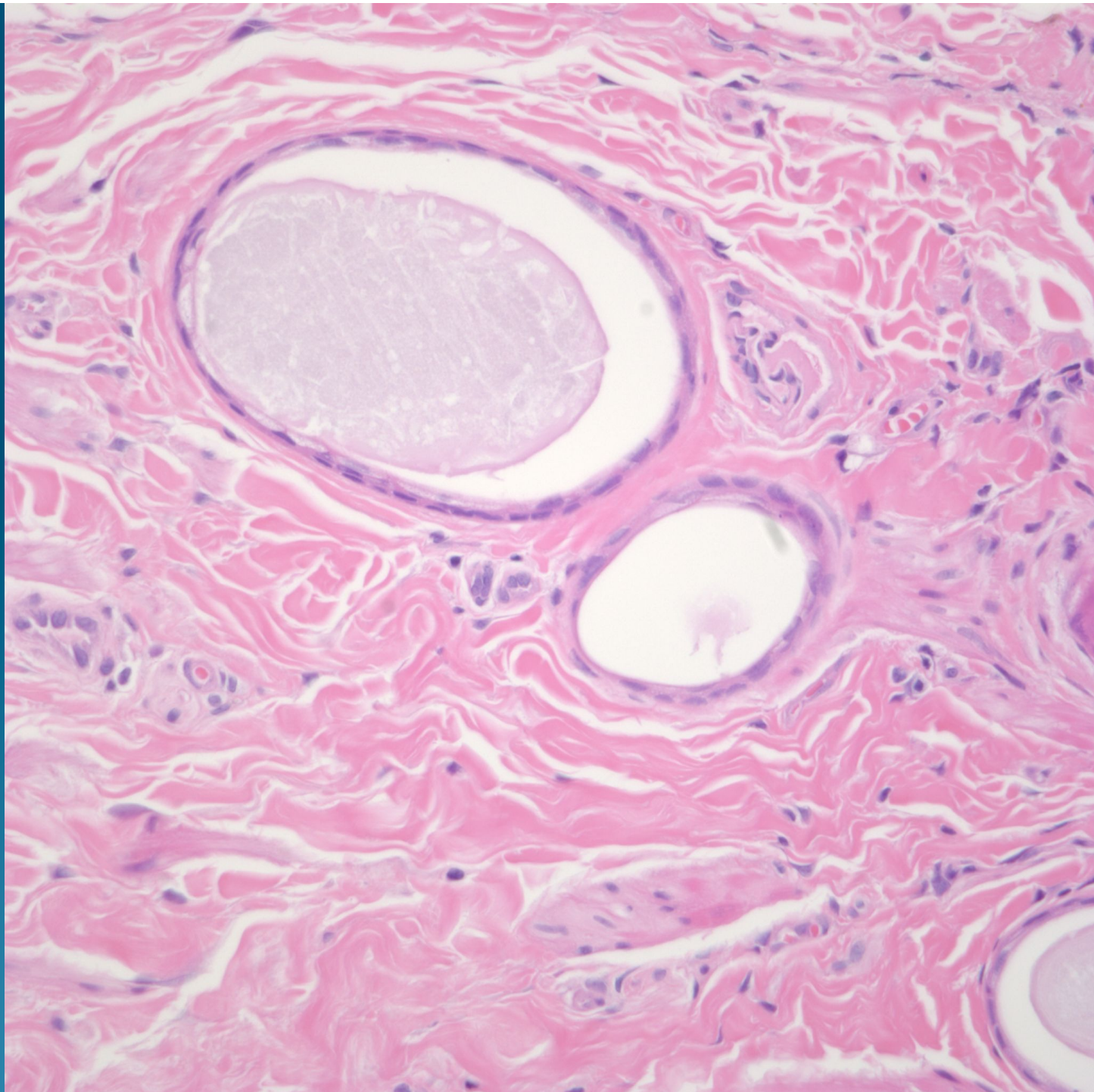












Syringoma arising with pigmented
Seborrheic keratosis-Vulva

Seborrheic keratosis

Comma-
Shaped
ducts

Syringoma

